Plexo Lombossacral

Chiara Beletato

Plexo Lombor

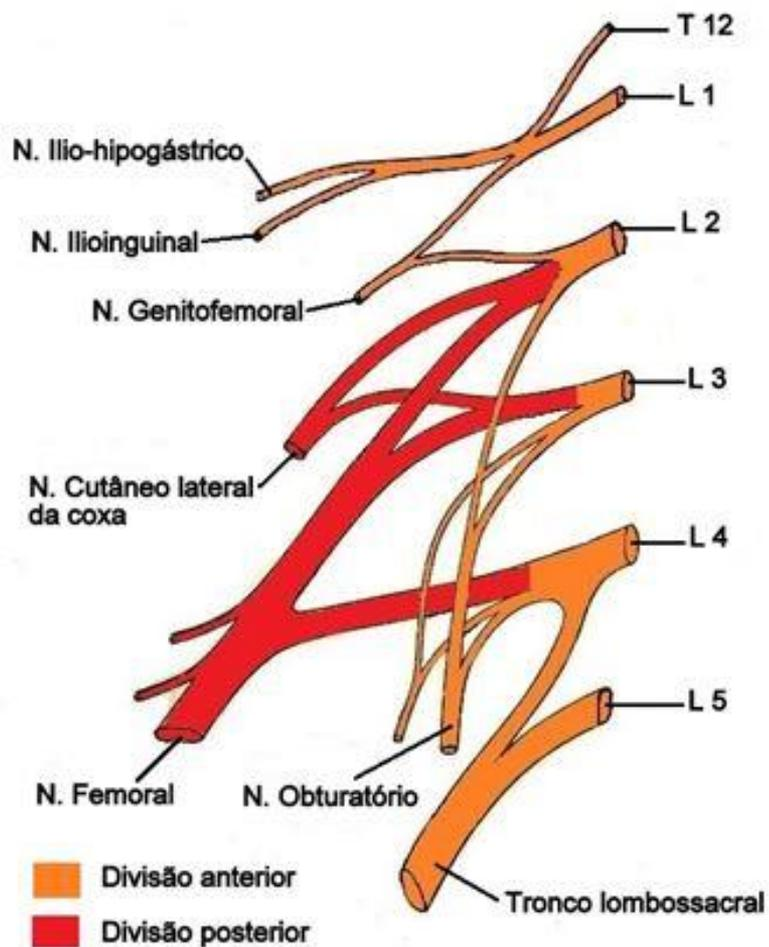

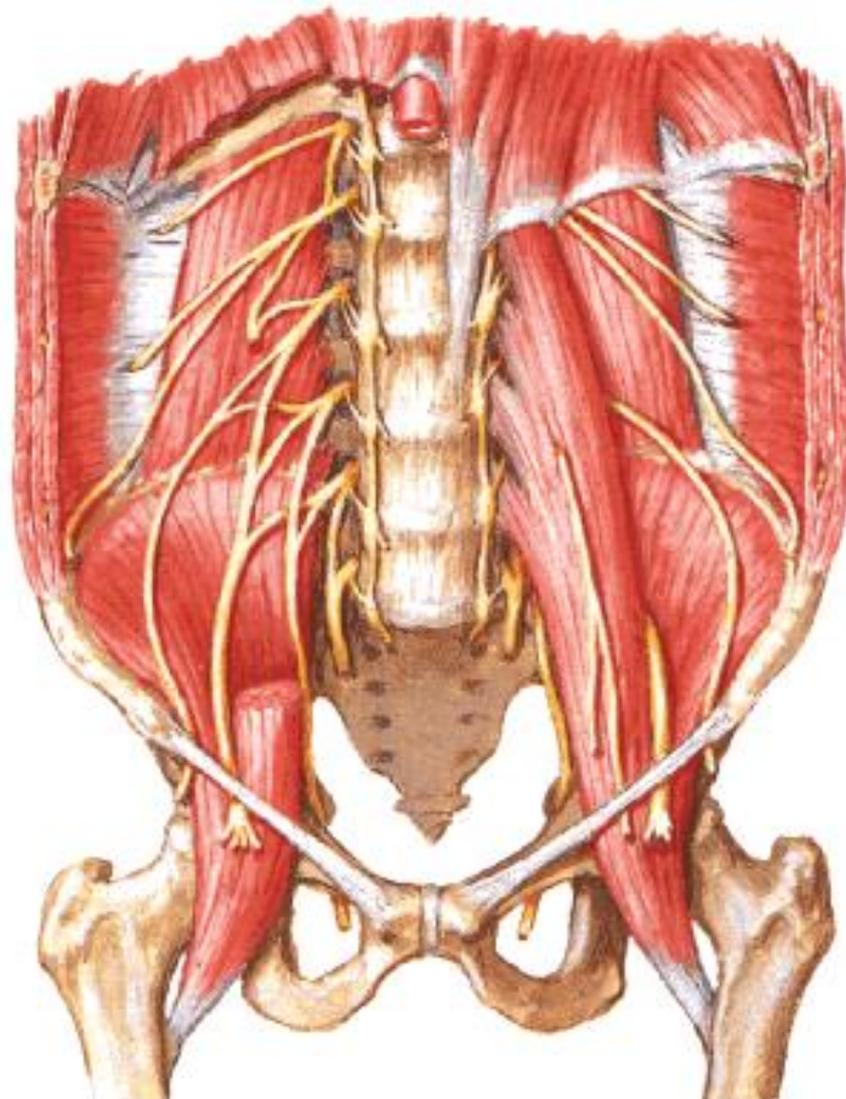

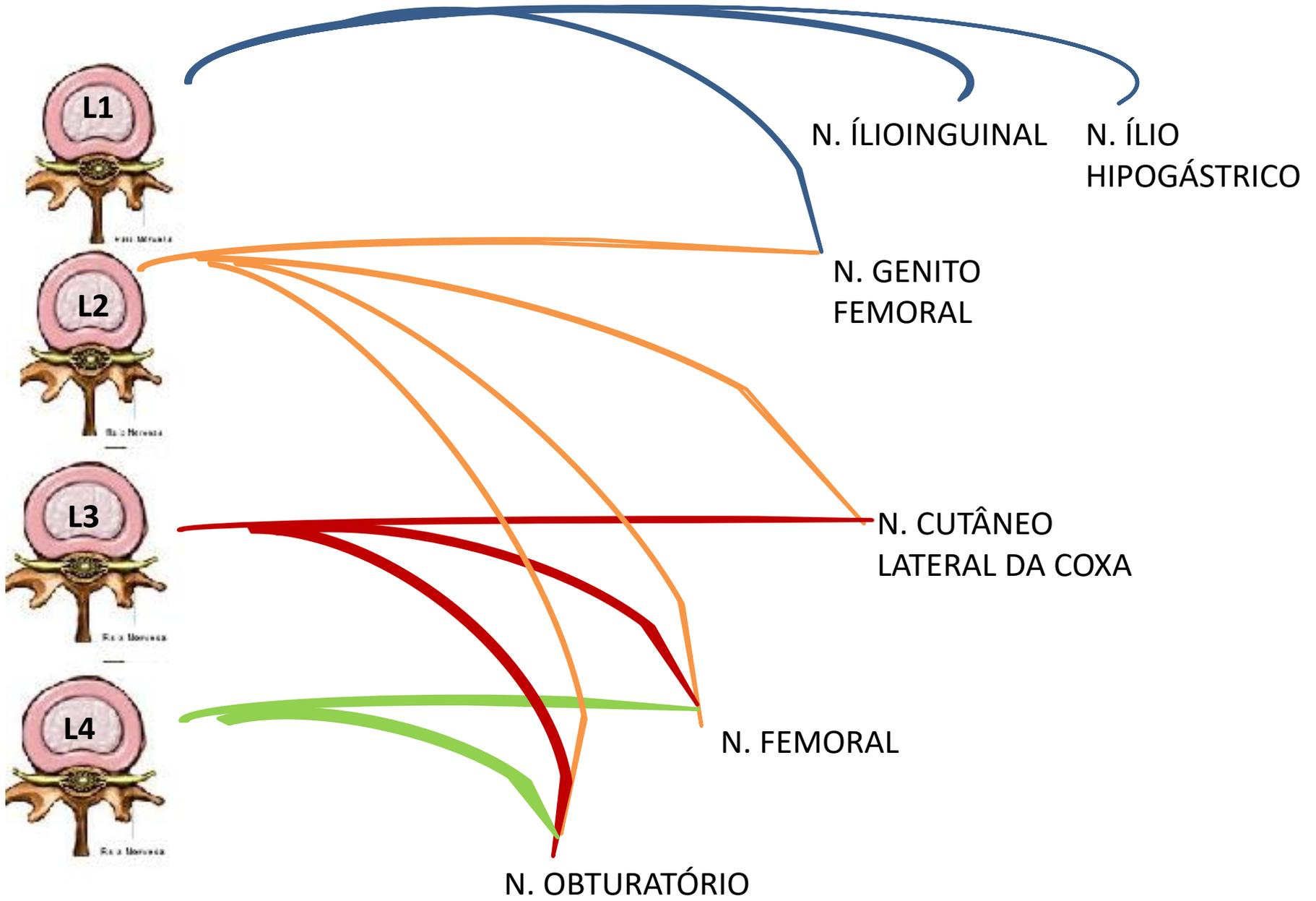

Plexo Sacral

Sacral and Coccygeal Plexuses Schema





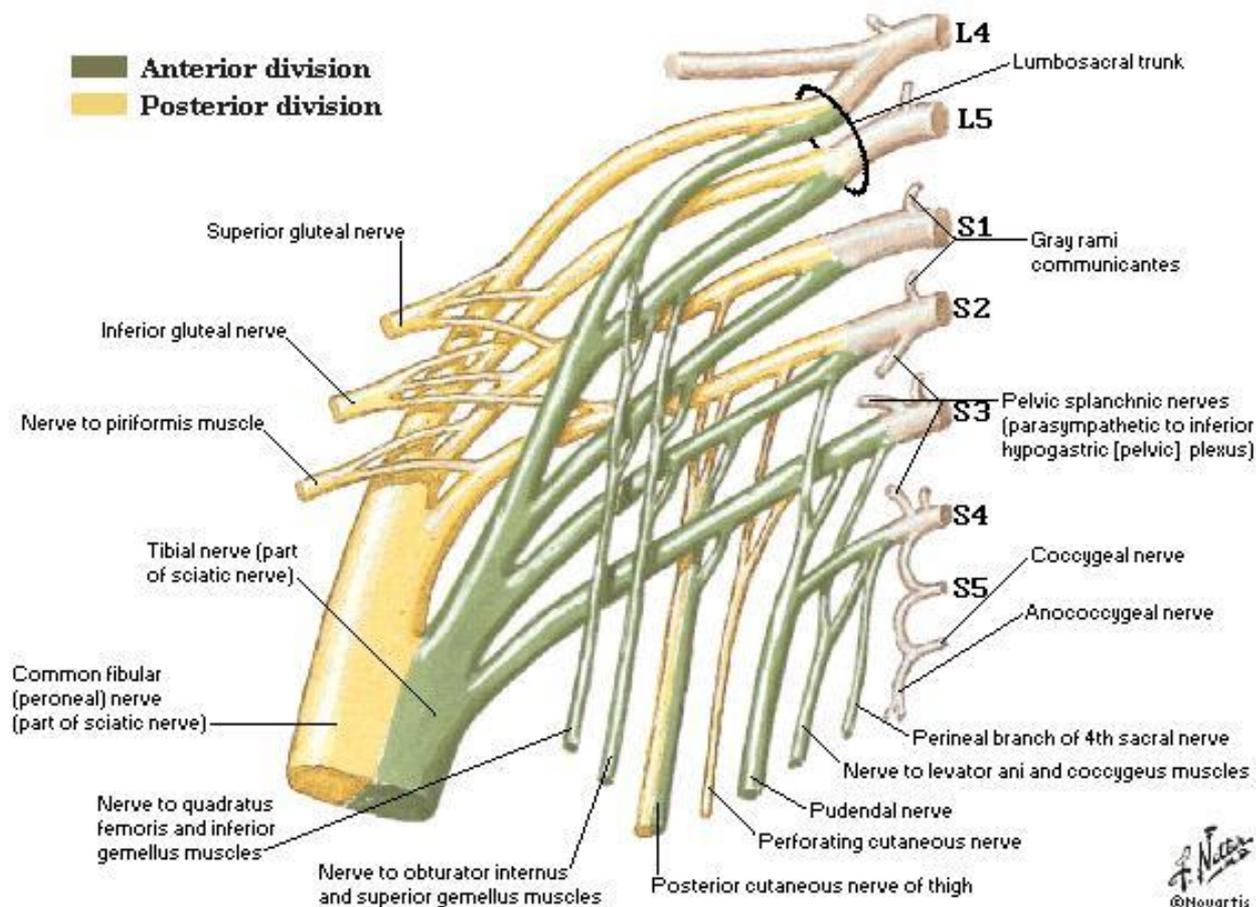

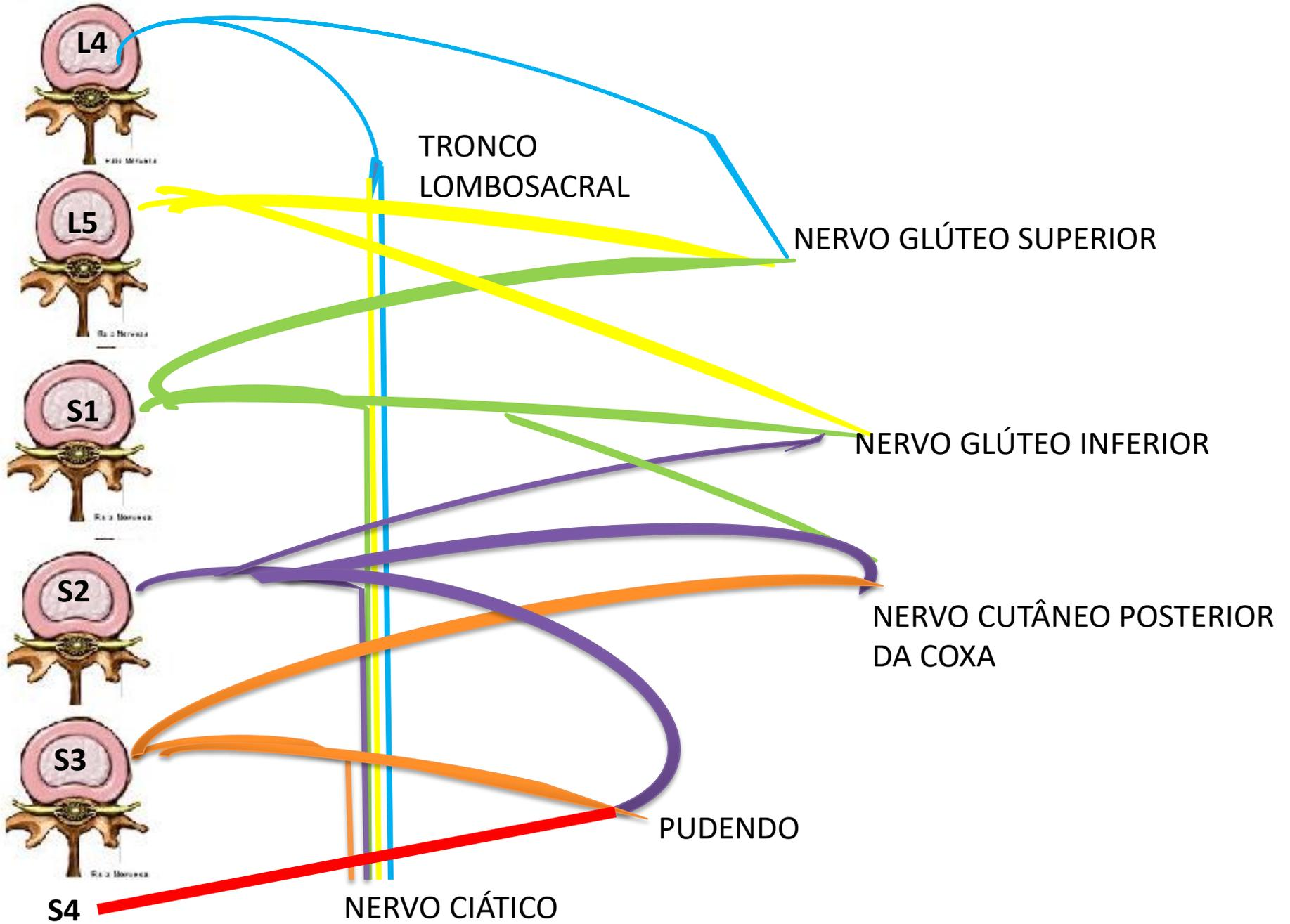

Nervo cutâneo posterior da coxa (S1, 2, 3)

Forame isquiático maior

Nervos glúteos inferiores

Nervo ciático (L4, 5, S1, 2, 3)

Segmento fibular comum do nervo ciático

Nervo fibular comum

Nervo tibial

Nervo sural

Nervo tibial

Ramos laterais do calcâneo do nervo tibial

Nervos plantares medial e lateral

